

## Patient Information Manual

**Know about** 

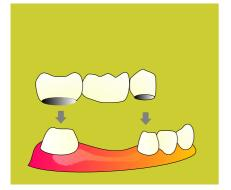

Dental treatment Procedures

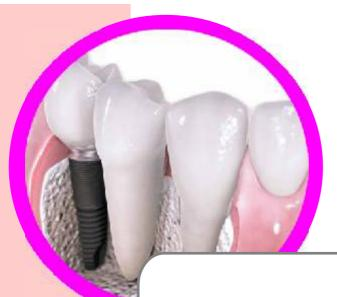

YOUR CLINIC DETAILS
WILL BE ADDED HERE



## YOUR CLINIC DETAILS WILL BE ADDED HERE

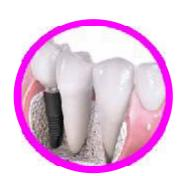

## Dental treatment Procedures

**Patient Information Manual** 

Rs.1900/-

Designed & produced by

SMART DOC°

www.smartdocposters.com

E-mail:info@smartdocposters.com

Ph:+91 9846244680

### Disclaimer note:

This edition is meant solely for spreading dental treatment awareness among the public. The views expressed do not necessarily reflect those of the publisher. No responsibility is assumed by the publisher for any injury or damage to persons or property as a matter of products liability,negligence or otherwise, or from any use of operation of any methods,products instruction or ideas contained in the material herin. Due to the rapid advances in Medical & Dental science, we recommend that the independent verification of diagnosis and drug dosages should be made.

Issued in interest of Public Dental Awareness



MATER MARK
WATER MARK

Dental ap\_intments

It's better to fi

ppointment for Dental treatr

As most Denta kindly call up a eatment procedures are timfix your appointments.

onsuming,

nt .

Missing appoin gents causes inconvenience t gether patients and will also at 2 t your treatment plan.

If you are und Soing long term orthodontic t Streent, missing appoir pents can seriously affect the patment procedure, res and in failure of the desired e ct!

Please help us serve you better by keeping yo was appointment at the right app

WATER MARK aw

## **Normals**

### **BLOOD VALUES**

### **Red Blood Cells (RBC)**

### **Erythrocytes (RBC)**

Male - 4.4 - 5.7<sup>6</sup>X 10/mm<sup>3</sup> Female - 4.0 - 5.2<sup>6</sup>X 10/mm<sup>3</sup>

### Hemoglobin

Male -14.0 - 17.4 g/dL Female -12.3 - 15.7 g/dL

## **Erythrocyte Sedimentation Rate** (ESR Westergren)

Male - <6 mm/h Female- <10 mm/h

**Blood Pressure** 

### White Blood Cells (WE

White Blood Cell Count -4.

### **WBC Differential Count**

Segmented Neutrophils -Lymphocytes -16 - 46% Monocytes - 4 - 11% Band neutrophils - 0-5% Eosinophils - 0-8% Basophils - 0-3%

### Coagulation

Bleeding Time - <9 min Clotting Time - 5 – 15 min

### **Platelet Count**

(Thrombocytes) -130 - 400

### Respiration Rate (RR)

12 breaths per minute

### **Heart Rate (HR) or Pulse**

60 - 80 beats per minute

### **Body Temperature**

36.5 - 37.5 ° C

### **BLOOD CHEMISTRY**

(Systolic / Diastolic) 140 / 90 mm.Hg.

Albumin -3.5 - 5.0 g/dL Alkaline phosphatase -35 - 100 U/L Ammonia - 20 - 70 ig/dL Serum Bilirubin - 1.5 mg/dL Blood Urea Nitrogen(BUN) - 7- 22 mg/dL

Cholesterol-total - 200 mg/dL Cholesterol-LDL - < 77.3 mg/dL or > 50% Cholesterol-HDL -< 40 mg/dL Triglyceride-< 195 mg/dL

Copper - 70 - 155 ig/dL Serum Creatinine Male - 0.8 - 1.4 mg/dL Female- 0.56 - 1.0mg/dL

Folic Acid (Folate) - 3 - 16 ng/mL

Glucose, fasting -59 - 105 mg/dL Glucose, postprandial -120 mg/dL

Iron -60 - 178 ig/dL Lactic Acid -9 - 16 mg/dL Magnesium serum -1.82 - 2.31 mg/dL Sodium -135 - 145 mEq/L Potassium -3.5 - 5.0 mEq/L Vitamin B12(Cyanocobalamin) -100-700 pg/mL

## <u>~</u>

).0 X 10/mm

75%

3 mm

# www.smartdocposters.com

**WATER MARK** 

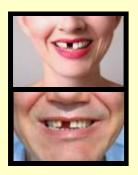

### The need

If missing the following

## Replace Missing teeth

h are not replaced by Artificial Dentures , oblems can occur...

The remaining teeth drift to the space of the

In due course, these teeth also may have

This causes mobility of other teeth.

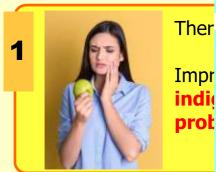

**Impr** indi prot

I be difficulty in chewing.

chewing causes,... ion & gastric (stomach)

removed tooth area.

to be removed.



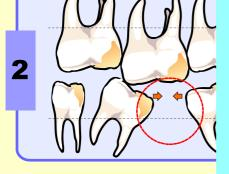

Your overall perse ity is ruined!

Cheeks shrink inside of the removed tooth space,

giving a prematul older appearance to the face.





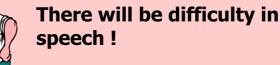

Correct pronunciation of some words may not be possible.

### Missing teeth should be as recommended by you

**Immediate tooth replacement** possible in case of emergencie

If the replacement gets delayed  $\leq$  rill be difficult to place dentures, due \bigsim inkage of the gums and surrounding tissu

laced with Artificial Dentures at the earliest, octor.

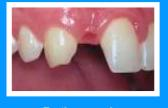

**Tooth removed** 

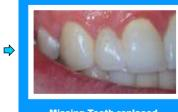

**Missing Tooth replaced** vith a ceramic crown & bridge unit

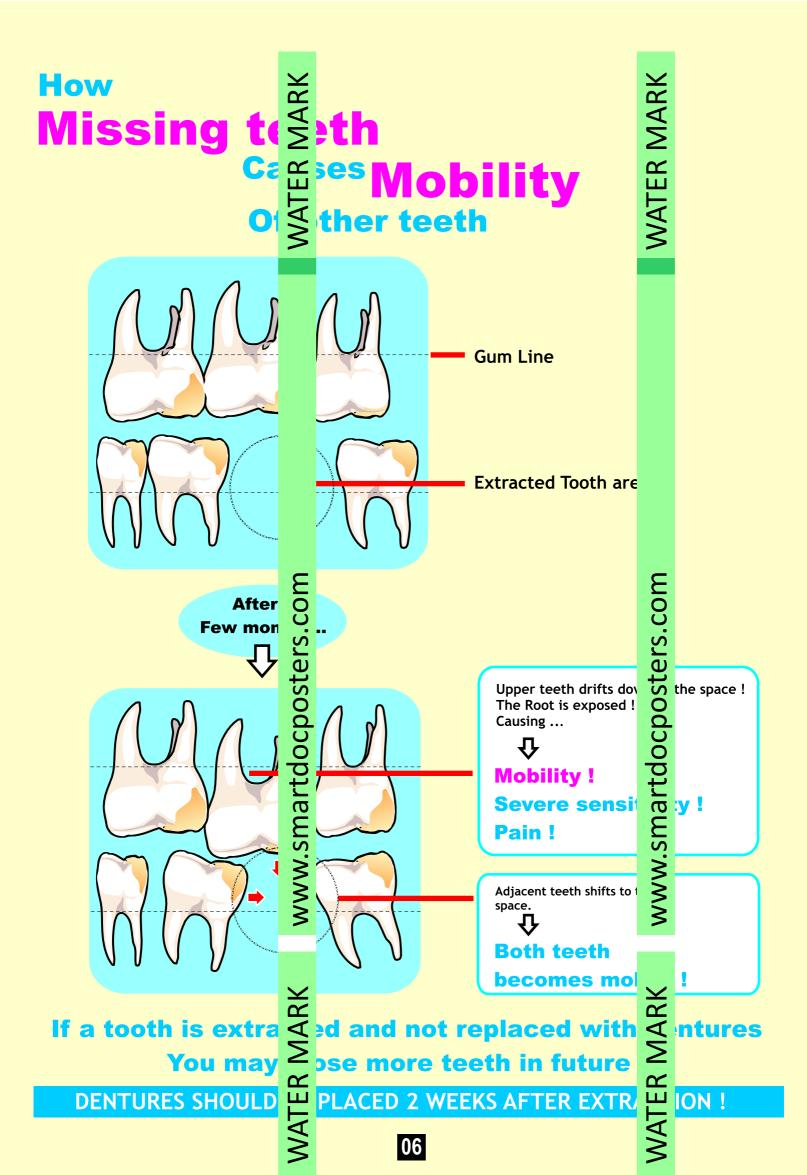

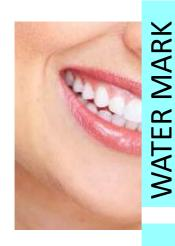

# Cer mic Cro & Bridge

FIXED :: NTURES

d ...

## The perf

### way to replace

natural tooth!

**How Ceram** 

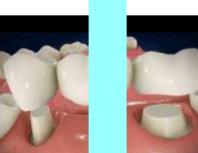

rown and bridge unit is

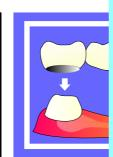

to the missing tooth area, ar n and bridge unit is fixed usii

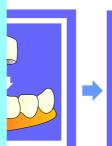

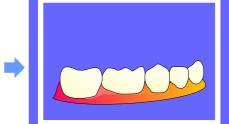

de into a conical shape. trong Dental cement.

### Natural to

The adjacent

On these, the

### like appearance!



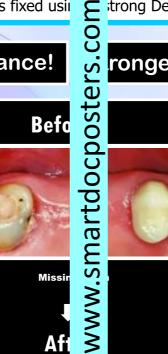

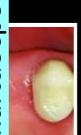



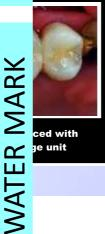

ced with je unit

## ronger & lasts longer !...

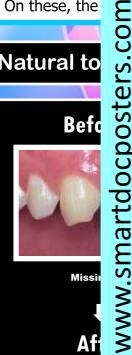

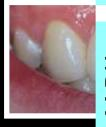

Missing tooth are ceramic crown



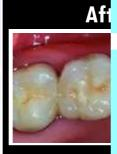

Missing tooth are ceramic crown

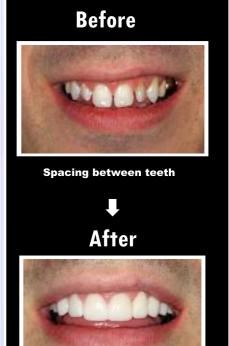

Spacing between teeth corrected using crown & bridge

## ZI WE CC WHAT CROWN BRIDGE **HOUT METAL**



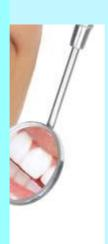

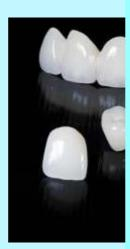



Recreating...

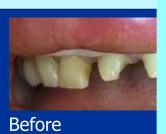

www.smartdocposters.com

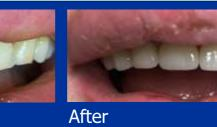

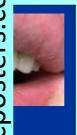

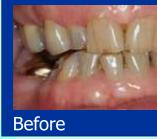



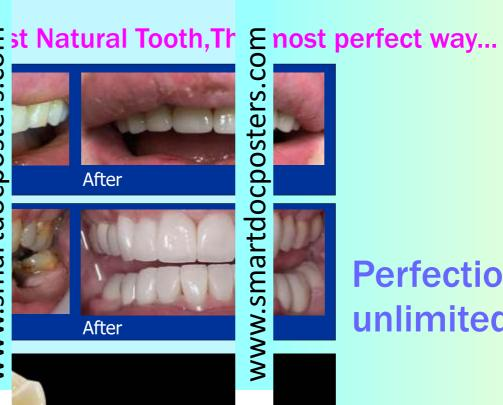

**Perfection** unlimited!





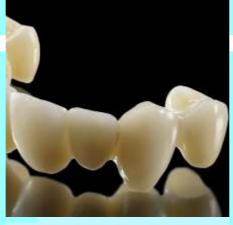





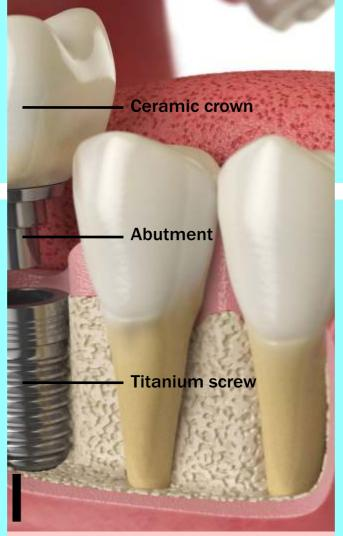

## Dent IMPIson ANTS to replace missing teeth Dent MPI STANTS to repla The most ad procedure in fixed den procedure in the jaw bone.

In Dental Implant 🛨 :edure, Titanium screws are surgicall These screws hav tensions (abutments ) in the oral cavi ial tooth is fixed!

Missing Tooth area

**WATER MARK** 

on to which the ar

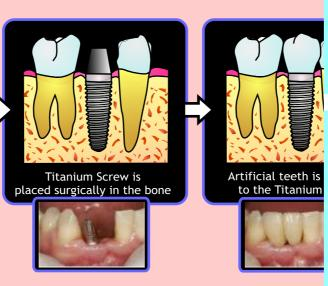



ced in the jaw bone.

**WATER MARK** 

09

# DENTAL II LANTS CER DENTI LER DENTI LER DENTI LER DENTI LER LER DENTI LER D

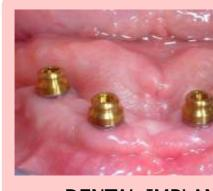

**DENTAL IMPLAN** 

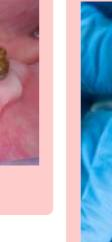





or lower

The overdenture r retained by implar jaw or both.

The overdenture is

More stable & comfortable than www.smartdocposters ordinary
Acrylic dentu XXX



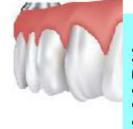

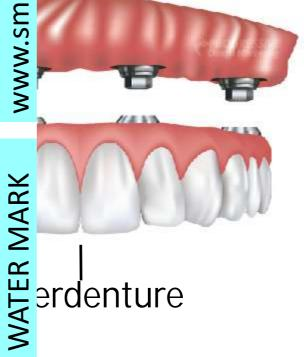

10

Removable C DENTU ES

Acrylic Dentures a used as a removable replacen to for lost

natural teeth an urrounding tissues.

Two types of Acr

Dentures are used ...

### **Complete D**

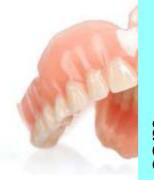

Complete dentures are teeth are missing.

ture



when all the

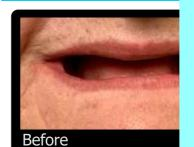

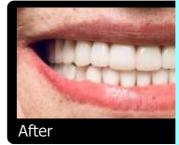

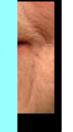



**Partial Dent** 

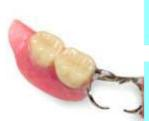

Partial dentures are use natural teeth remain.

www.smartdocposters.com

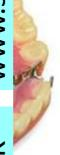

ien some

WATER

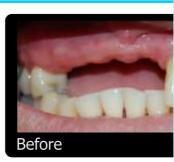

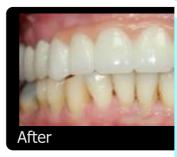





# REMOV WATER MARK BLE

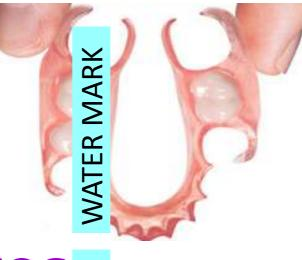

Dentures

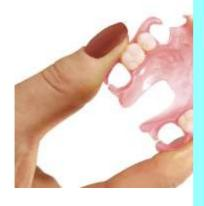

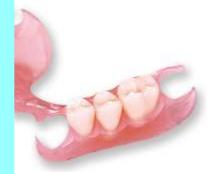

ible Dentures with Or Comparing F





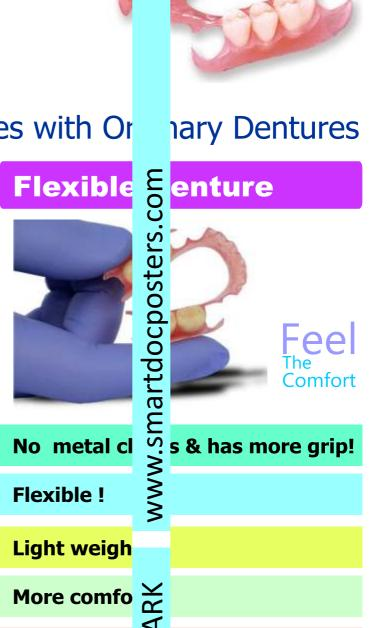

Ordinary D

Has metal clasp:
It is rigid

Montage Property of The Property of

WATER

**Has weight** 

More comfo
No stress!
Unbreakable

Not comfortable  $\succeq$ 

Stress to underl  $\geq$  | tissues

**Breakable** 

12

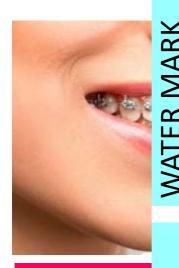



For a perfect smile

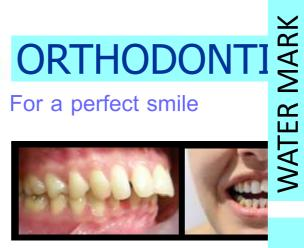

## Treatment



## Malaligr

## ent of teeth Can cause m

problems like...

- **Facial** 
  - pearance is compromised
- High
- of gum disease & tooth decay
- 3 Speed
- lefects, breathing problems, che
- May c
- = se psychological disturbances
- 5 Procli
- teeth are always prone to frac
- 6

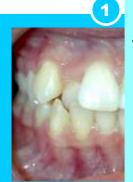

Teeth after orthodor

**Before Trea** 

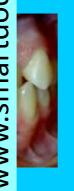

MARK WATER rrection.

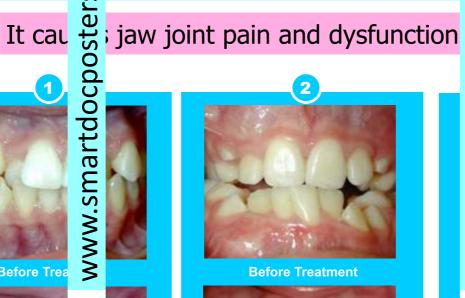

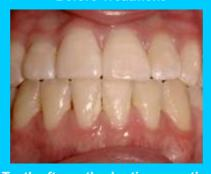

Teeth after orthodontic correction.

ng problems

www.smartdocposters.com

**WATER MARK** 

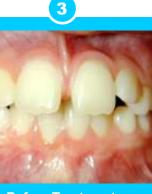

**Before Treatment** 

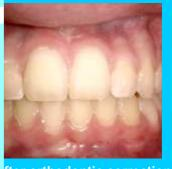

fter orthodontic correction.

## 

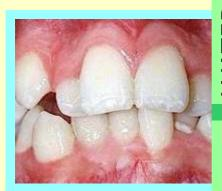

**Crowded Teeth** 

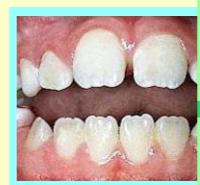

**Open Bite** 

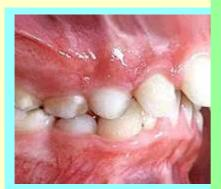

**Protruded Teeth** 

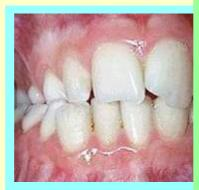

**Cross Bite** 

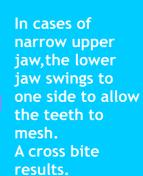

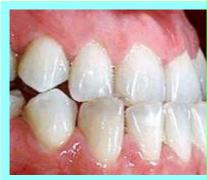

**Under Bite** Lower front teeth protrude beyond uppe

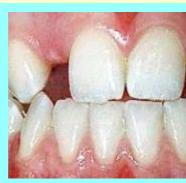

**Missing Teeth** 

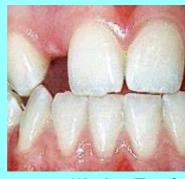

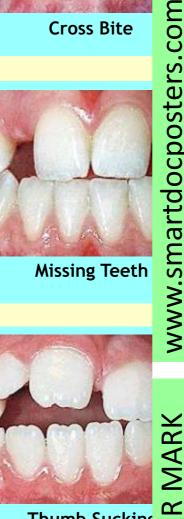

Thumb Sucking



Thumb sucking habit can deform nearby teeth and supporting bone.



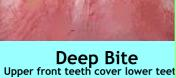



www.smartdocposters.com

## Types of STHODON STIC Treatment

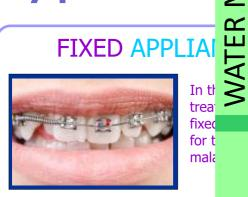

fixed for t mala

In the treative braces are the teeth rection of l teeth.

## RE WABLE APPLIANCE



A removable appliance is used for correcting malalignment of teeth.



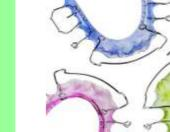

### Types of ORTHODONTIC BRACES





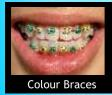



## **CLEAR ALIGNERS**

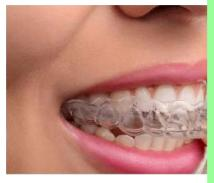

A series of clear aligners are us malalignment.

This appliance can be removed

w.smartdocposters.com

correcting

user.

### **MYOFUN**

These appliand chewing musc relationships.

These are a se



BITE PLANE



FRANKEL APPLIANCE

## ONAL APPLIANCES

e the facial and masticatory or correct the skeletal and dental

of myofunctional appliances.





R JUMPER LIP BUMPER

ACTIVATOR





**WATER MARK** 

TWIN BLOCK APPLIANCE

HERBST APPLIANCE

### Almost invisible!

■ Flexible!
■ More comfortable than fixed
■ Quick results!

WATER HAPPEN STATEMENT ST

## FACTS TO I ≥ IOW about ORTHODON' E C Treatment

**WATER MARK** 

What is the rig

age to start the trement?

the age of 7

treatment plann ; can be done.

The right age to start the treatment is by ears.

At this age the blems can be identifie and the

Is the treatme

by taking medic ਲੂੰ s.

painful?

There may be very mild pain during the stage of the treatment. But this can be

Sgining artdocposters. Service of the servic

Is there any negation for removal of tee

If the teeth are Enwded, and if here is space, removal ( seeth may be required)

enough

What is the du\_tion of treatment?

Usually it make desired result.

Let 8 to 18 months to graph the desired result.

Let 8 to 18 months to graph the desired result.

## Tooth De ay or Dental cases as How it occurs?

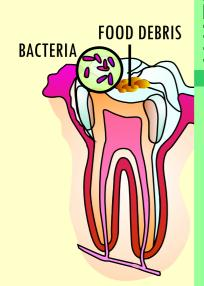

Improper brushing le food debris on the t The oral bacteria ac this food debris

Tooth decay or d caries,



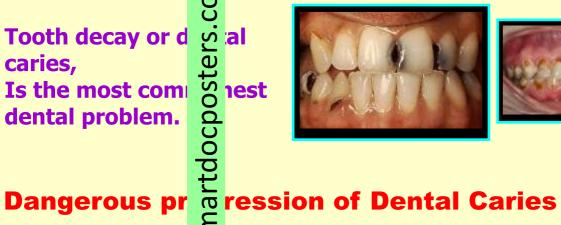



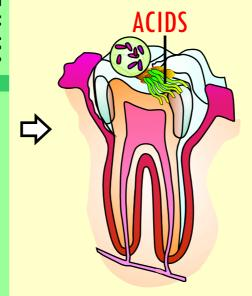

This produces acids. These acids corrode and destroy the teeth forming cavities.

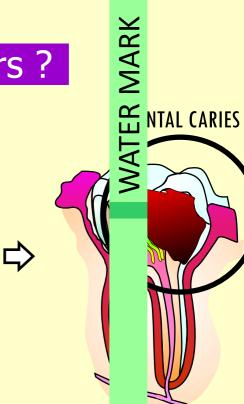

Thι toc

ntal caries or ecay occurs.

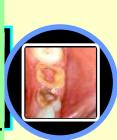

## If left untreat

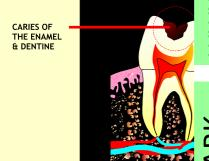

**Tooth decay of Ena Dentine layer** At this stage the tooth can be sa **FILLING** 



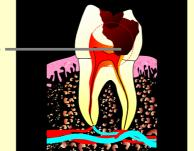

Tooth decay spreads to the Pulp. At this stage, The tooth can be saved by

**ROOT CANAL TREATMENT** 





CARIES LEADING





r spreads to the Pulp forms an ABCESS. ere pain & swelling. OTH SHOULD BE **EMOVED!** 



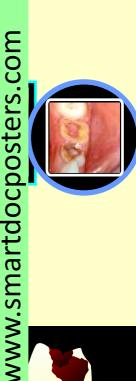

## Types of TO TH FILLINGS

## TEMPORARY FILLIN

In some cases **medicate Temporary fillings** are **c** before doing permanent fi

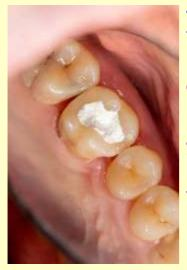

Thes mporary fillin ill not

Get pern next appo itsel reco your

last de nt at the ent nded by :ist.

## SILVER AMAL # M FILLINGS

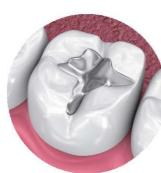

ost hardest durable dental lings

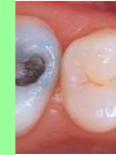

they have

operties, ney are the

etallic

They are Mainly used filling posterior teeth

### **GLASS IONOMER FILLIN**

Almost tooth coloured filings

### Used for:

- Temporary fillings.
- 2 To fill tooth decay that is located around the gumlir
- For filling Baby teeth.

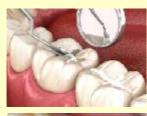

**Glass Ionor** cement has Fluoride cor which helps prevent fut cavities fro developing.

rtdocposters.com

### **INLAYS & ONLAYS**

- They are used to fill molar & prem when the tooth cannot be saved b
- They are fabricated in labs, and to the prepared tooth cavity.

**INLAY** Inlay is for filling only the pits and fissures of the teeth, mainly involving the chewing surface between the cusps. Or

eeth, nsic filling.

emented on

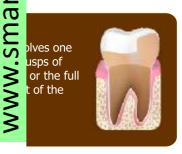

**GOLD** INLAYS & ONLAYS

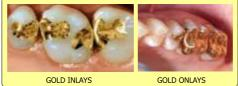

Inlays & Onlays can withstand hard t

**CELAIN** INLAYS & ONLAYS

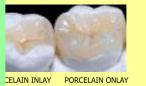

orces, than other fillings!

**WATER MARK** 

## TOOTH CO URED COMPOSITE FILL IGS **WATER MA**

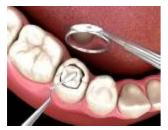

Th S CO ma 🕰

ooth coloured ite fillings are a strong resin



These are available in various tooth shades.

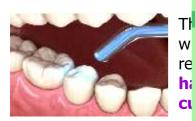

oth cavity is filled is tooth coloured aterial and is et using light technique.



Worn off tool enamel can be reconstructed using Tooth coloured composite filling

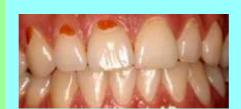

Before treatment

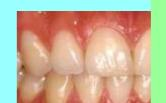

After treatm

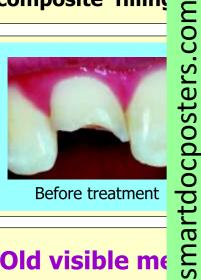

Before treatment

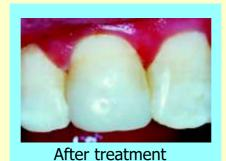

reconstructed usi coloured compos fillings.

**Broken tootl** n be **Footh** 

Old visible me amalgam filli replaced with Toot Sourced composite fillings.

can be

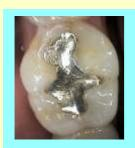

Visible metallic fillings (amalgam fillings)





Gaps between teeth ca

closed using Tooth coloured co

Before treatment

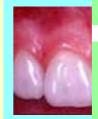

After to



ent

fillings.

an

Denta aries, involving the pulp causes severe in!

# But the tooth can be saved by... CANAL TREATMENT The infected Pulp is removed

The infected Pulp is removed ne tooth is filled inside from the root t

ROOT NAL TREATMENT - DIFFERENT STA

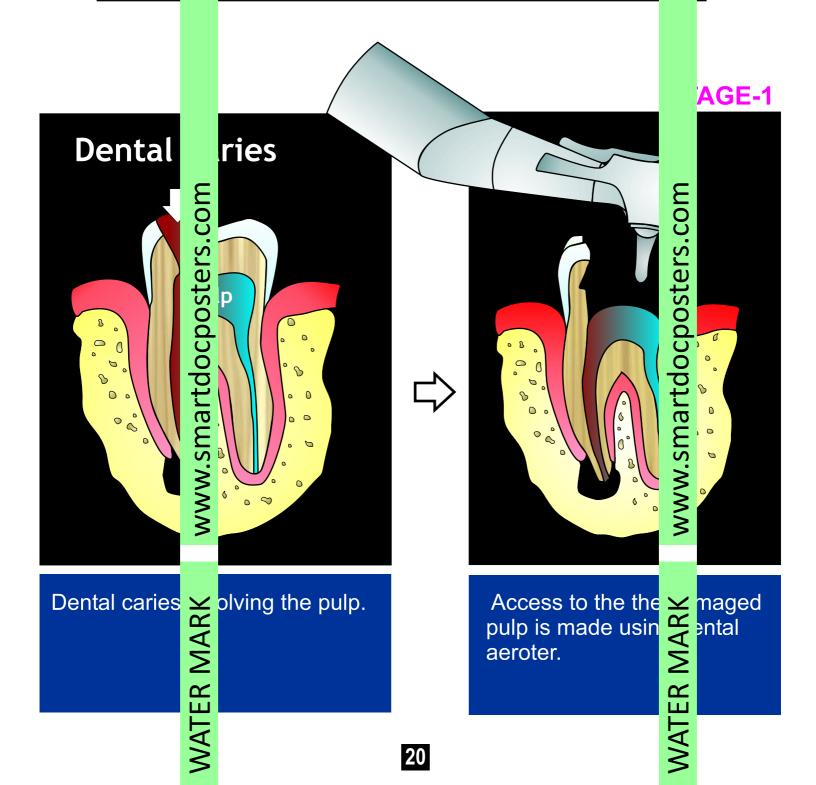

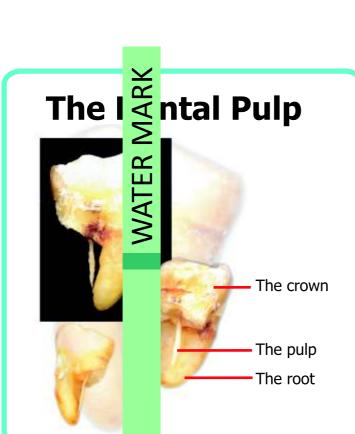

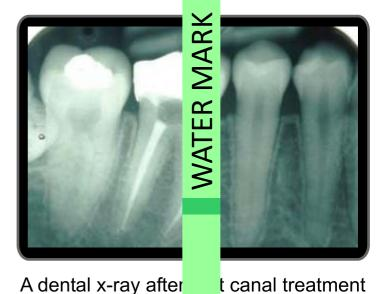

**STAGE-2 STAGE-3** STAG www.smartdocposters.com www.smartdocposters.com ulp is The damage The root canal is n is then The **WATER MARK** completely vith a ceramic capp oved sealed with an inert using endoc С material called 'Gutta crow instruments ne canal percha'. is cleaned.



**Points to note Before tooth remo** 

ER er food should be cen before tooth removal.

Before Kindly

th removal, orm your Doctor If you are ,...

ng from any illness Suff

any medicines Tak

c to any medicines Alle

**your Doctor has** ribed any medicines p to be taken ore tooth removal, kindly do so.

Dental extraction is almost a painless procedure as it is done under local anaesthesia.

If any pain if felt during the procedure, it may be because, the tooth is infected at

Thus, the procedure can be continued only after taking medications prescribed by the doctor.

Pr int ladies and breast ing mothers kindly rm the fact to the Doctor.

## Care

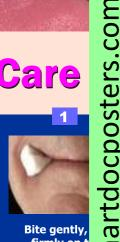

Bite gently, firmly on t **COTTON GAUZ** will control ble Remove it aft

bleeding h



## <mark>ter Tooth removal</mark>

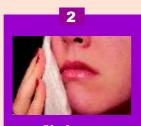

**Placing an ICE-PACK** On the cheek will reduce bleeding and swelling.



**AVOID HOT, STICKY** & HARD FOOD.

Do not use STRAW for drinking.



Tak SOFT, C



Gargle mildly with **LUKE WARM SALT** WATER 8 hours after tooth removal. Do so 3 times daily for 3 days.

consult your Doctor if there is ,...

OD

Severe pain, after the day

Uncontrolled bleeding or swelling.

of tooth removal.

Rashes , itching ,swelling or redness of the eyes, after taking medicines.

NO SMOKING,

**NO ALCOHOL** After tooth removal and during medication.

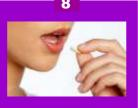

Take the prescribed **MEDICINES** at the right time.

 $\overline{\mathbf{\alpha}}$ URE oth octor If there i at the si removal, will remo t the ent. 回

22

e tooth

eth to be

**WATER MA** 

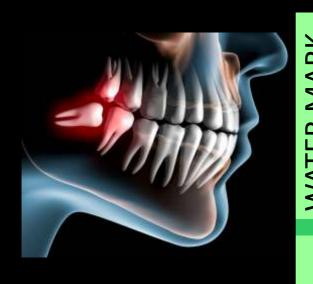

## nis condition, the majority of the tool ains embedded (impacted) in the jav

npacted Teeth

oval of this tooth, requires much car rmal tooth removal.

## Which teeth are me

Wisdom tooth or Third mol

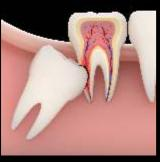

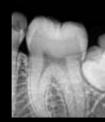

They are the most commone impacted tooth.

## often Impacted?

Maxillay (upper jaw) Ca

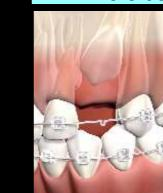

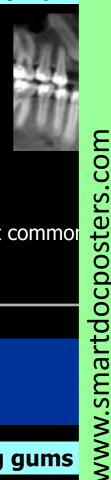

The second most common impacted.

## ptoms of acted teeth

swollen, or bleeding gums

breath

smartdocposters.com

taste in your mouth

□ culty in opening your mout

when opening your mouth, hen chewing and biting.



## Orthogr Ethic Surgery for corre In of facial deformities

maxillofacial st The aim is to of jaws and te

Orthognathic s ry,or corrective jaw surgery is perf by an oral and on.

ct,... skeletal and dental irregulariti shoulding the misalignment

Orthognathic s chewing, spea

ery, improves the overall aesthetic a and breathing.

arance and functions like



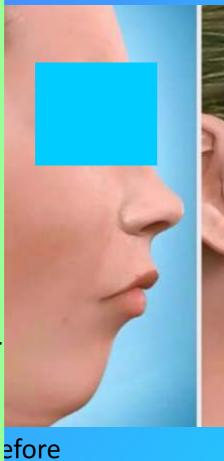

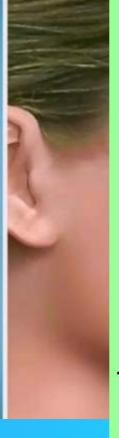



**WATER MARK** 



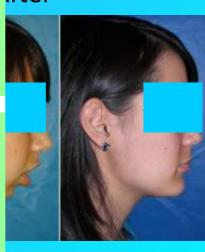

After

Before

After

Gum (Sease Sease)

The harmful if left untreat Sease In the sease of t

### First stage

**Painless** Gums are red & swo Bleeds while brushin Bad breath

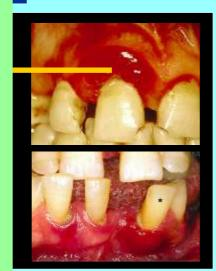

### Treatment

Ultrasonic teeth clear **Brushing & flossing** Medications

### Second stage

Gums detach from to Tooth root is expose Pain & sensitivity occ

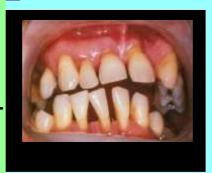

### Treatment

www.smartdocposters.com Ultrasonic teeth clear Brushing & flossing Medications and... Gum flap surge

### Third stage

BONE DESTRUCTION TOOTH IS LOOSE!

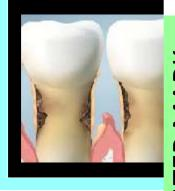

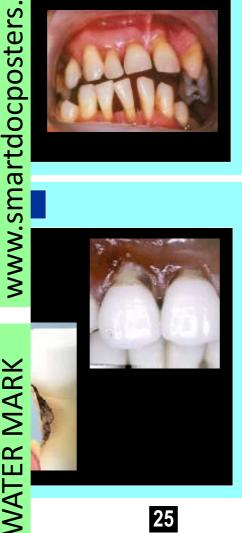

### Treatment

Tooth removal maybe the only optic

**WATER MARK** 

# Gums are detached away from the In this case

Gums are detact I away from the tooth, in case o disease.

vere gum

In this cas **GUM FLA** to save th

**URGERY** is done, eeth.

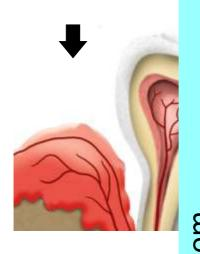

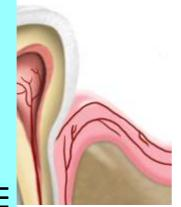



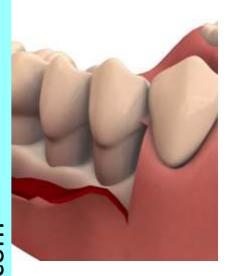

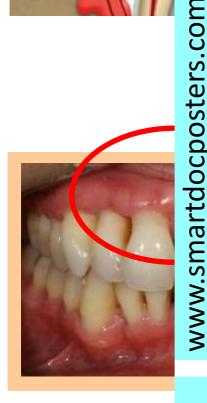

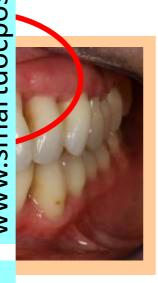

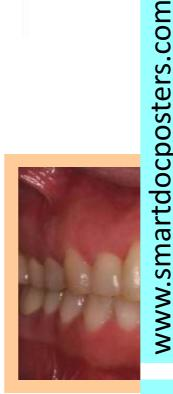

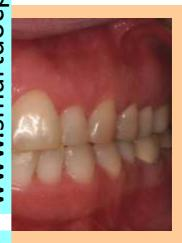

Gums deta deta deta deta described ed away from the to severe gu

Gums are to p to p gum f with the surgery. The surgery is a surgery in the surgery is a surgery in the surgery in the surgery.

## Gum cyline in DIABET PATIE TS

The occurrence o and **GUM DISEA** 

is more in **DIAE** 

ENTAL CARIES OOTH DECAY) **IC PATIENTS** 

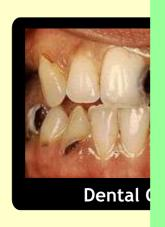

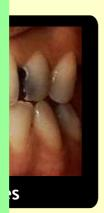

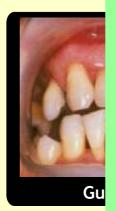

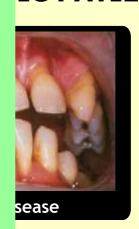

## DIABETIC DI E TAL CARE

Do not let 🔁 culus immediatel §

If possible to each meal.

deposits ac mulate on your teeth. get it cleaned

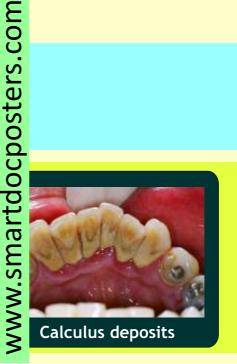

03

Use teeth just gum care much cines,...as prescribed your doctor.

Do dental ≝eck-up every s ≝ months!

# Saling Ultr sonic cleaning of teeth

This CAL and whic brus

ocedure removes **LUS DEPOSITS** 'AINS, annot be removed by g or flossing.

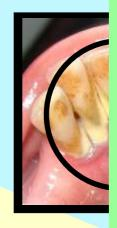



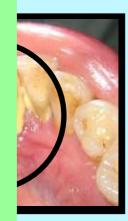

deposits



smartdocposters.com

This is a painless procedure done ultrasonic cleaning device.

Scaling procedure causes NO DAMAGE TO THE TEETH E



**WATER MARK** 



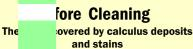

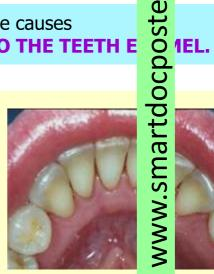

After C

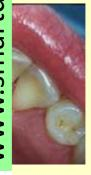

ng

should be done once every

WATER MARK months



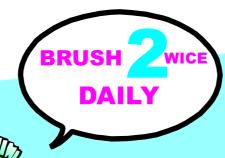

## -The right

**Brush twice da** 

Remember to b before going to

Change your to every 2 months -do not use fray at night

orush

**WATER MARK** 

ooth brushes

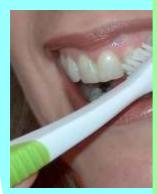

The brush is held with the 45 degree angle to the to make certain that the bris gum line.



chnique

es at a face, e at the

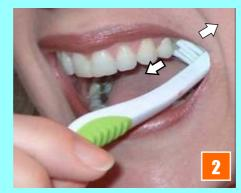

Start brushing in a back and forth motion.

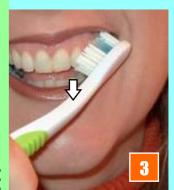

teeth is brushed in a down on,and the lower teeth in an otion.

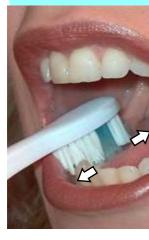

The chewing surfaces of scrubbed, using a short t movement

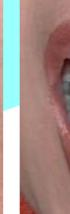

th are nd forth

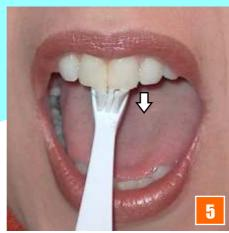

To clean the inside surface of the teeth Tilt the brush vertically and make several gentle up and down strokes using the front half of the brush.



Fina whic

The

war

upw

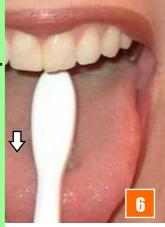

tongue is also brushed, remove the bacteria and ur breath...



# KEEP YOUR TE STRONG & HEAL HY

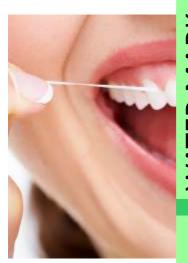



Remnants of fo the teeth ,which brushing must k particles in between nnot be removed by removed by .....



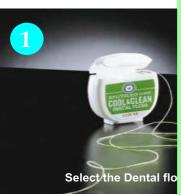

www.smartdocposters.com

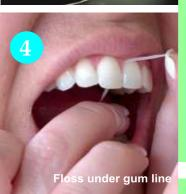

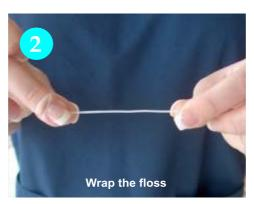

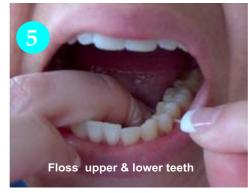

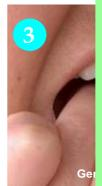

**NATER MARK** 



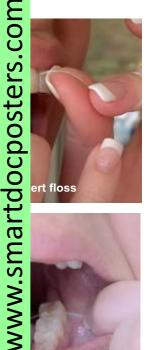

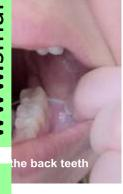

Flossin Weery day
Keeps yo Teeth Strong & Harring althy
30



# Dental Bleac Ing TEETH WHI

### TRAY BLEACHI

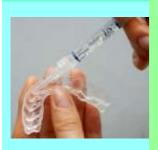

is then placed over teeth for some time to eve the required lt.

bleaching gel is

ied on to a flexible

## wo types of Dental bleaching

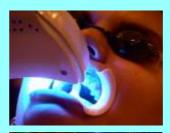

fast € for te This (

LASER BLEACHING

single

Laser

hing is a ve technique hitening.

e done in a

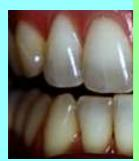

Before t

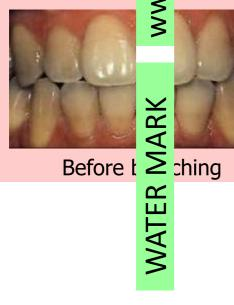

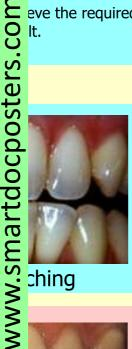

ching

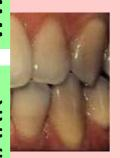

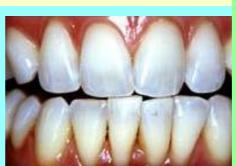

After bleaching

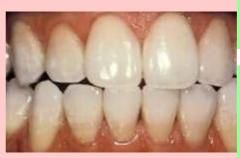

After bleaching

**WATER MARK** 

www.smartdocposters.com

## Denta VENEERS

the tooth to prove the appearance.

These shells are bond the front of the teeth changing their COL **SHAPE** & SIZE

Dental venee are wafer-thin ceramic shells tooth colour signed to cover the front surface.

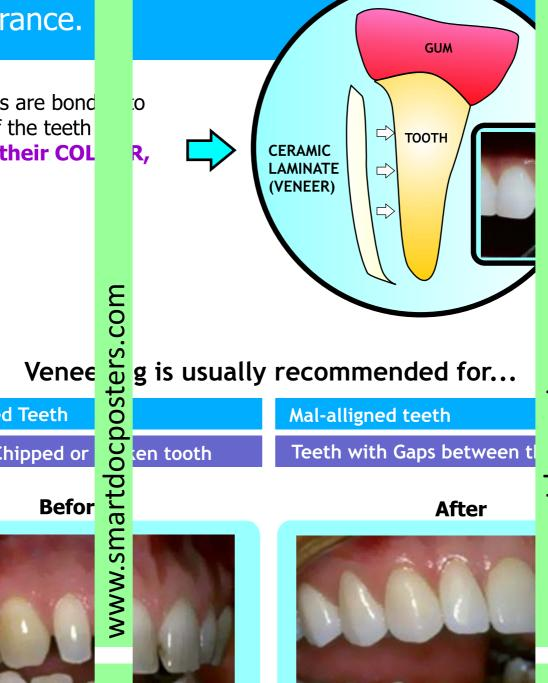

**Discoloured Teeth** 

Abrased ,Chipped or

Teeth with Gaps between t

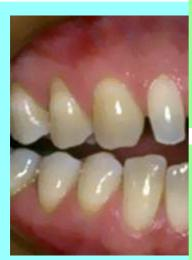

Spacing in WHE

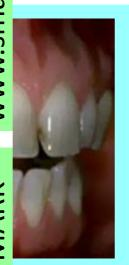

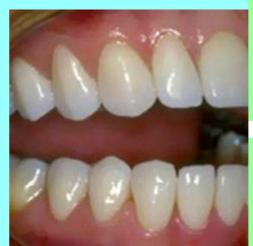

After Ceramic Vened

www.smartdocposters.com MARK

₩ E

## The use of LASER for Dental treatr The use of

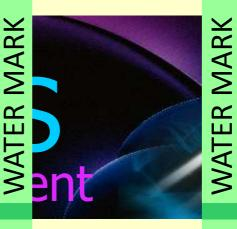

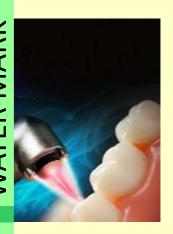

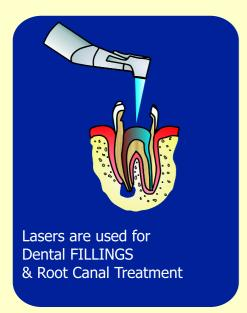



Lasers are us benign tumo Pain - free a method.



remove rough a ture - free

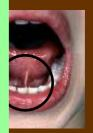

ılum or fold ngue causes,.. ttachment can be h lasers.



After



Lasers are used to reshape gum tissue associated with gummy smile.

Lasers are used in gum flap surgery, to re-attach the detached gums due to severe gum disease.



Lasers are us whitening or bleaching

Before bleaching





teeth







Laser TOOT

A thick

Below

Tongu This fr

remov



used for treating **NSITIVITY** 

### Advantages of Laser treatment

Less pain during the treatment procedure,

Reduces anxiety in patients, who are unco

Laser treatment minimize bleeding and sw

Preserves more healthy tooth during cavity

by avoiding the use o

table with the use of a

. There may be no ne

oval.

esthesia.

tal drill.

r sutures.

## Der al Sealants

to pr ent tooth decay in Children

Tooth dec

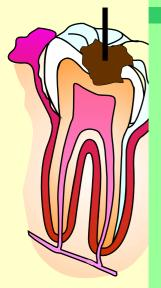

Dental sealants are a tough material that protect the gro and pitted surfaces of the te especially the chewing surfa the back teeth, where most cavities in children occur.

astic ed ٦, s of the

The tooth is cleaned, then curing light.

the sealant n Sprial is brushed onto the groups of the tooth and hardene ith a special

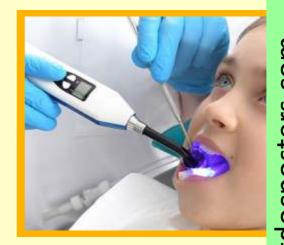

and easy and n be visit or recall

Sealant appli con is quick completed at \sum\_{i} r child's first

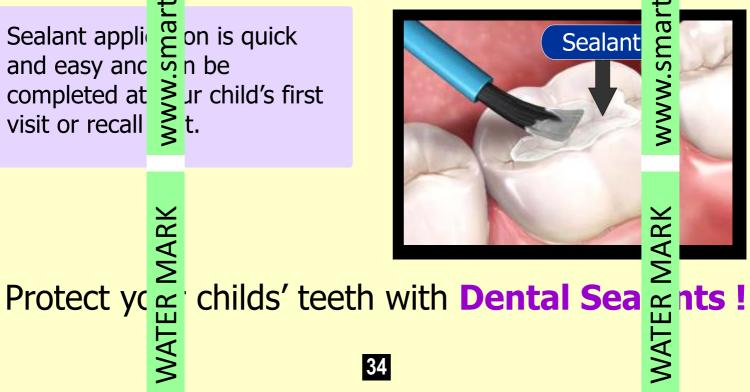

## The need for

## Early Or and ontic Treatment In children

# WATER MARK terceptive odontics

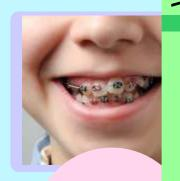

This is done when t child is still growing and have most of th primary teeth.

### The aim of this early orthodontic treatment is

- Correct facial asymmetry by directing jaw 01
- 02 Shifting protruding teeth into place to min trauma.
- 03 Making space for the grown-up teeth to co
- 04 Helping with crowding to prevent permand getting impacted or erupting at the wrong
- 05 Correcting problems with chewing and spe
- 06 Boosting the Child's confidence and self-es

### th.

the risk of

n straight.

eth from es.

3.

### Phase 1 Orthodontic t

an appliance lik oppace bring the teeth growth pattern

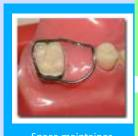

**WATER MARK** 

## E ment

This phase invo 2 a child wearing maintainer, P 🔂:al expander or Limited brash, which aims to 🚼 jaws in normal

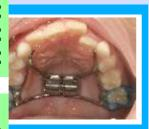

Palatal expander

## Phase 2 Orthodontic tre

Phase-2 begins aro the age of 12 or 13, which ma Fixed braces , Re Pvable appliance or Inv ign (Clear aligners) This will the bite and give t healthy smile.



Fixed braces

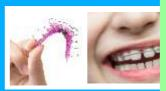

Removable appliance

onsist of to correct a beautiful,



nvisalign

MARK

# Bab Root Ca al Treatment





When the sof **Pulpo** as "Bal save th

tal caries (Tooth decay) affects Ilp inside your child's tooth, y or Pulpectomy also known oot canal", is performed to nfected baby (primary) tooth.

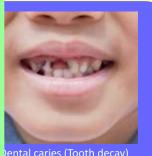

## **Pulpoto**

In pulpotomy part of the pugis removed and

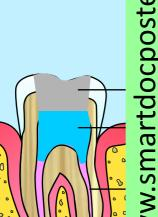

**WATER MARK** 

e crown

Permanent filling

Medicated filling ollowing pulpotomy

he vital pulp in the oot is maintained.

ay after

lpotomy procedure

## Pulped

In Pulpecto procedure, ge pulp of both the cr grand the root is rem 2 ed and filled.

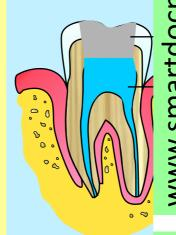

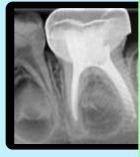

## omy

Permanent filling

The crown & Root pulp is removed & filled with Medicated filling following pulpectomy.

**WATER MARK** 

X-ray after pulpectomy procedure

Some oral p blems which requires Immediate state intal consultation

ORAL PF -CANCEROUS LESI d potential of becoming cance

## Having increases

Leukoplakia

Leukoplakia is a cond tongue, gums or the

The patches are not

seen as white patches on the le of the cheeks.

ful .

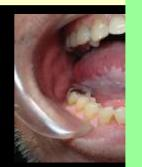

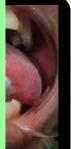

## **Erythroplakia**

A fiery red patch, Most commonly seen mouth, and inside of

he soft palate, the floor of the cheeks.

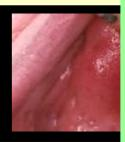



## Submucous

Oral submucous fibro and progressive fibro

There is stiffness of o inability to open the



is characterized by inflammation f the submucosal tissues.

th, and difficulty in eating.

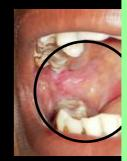



## Lichen planu

Oral lichen planus is mucous membranes

They appear as white or open sores.

These lesions may ca

is characters from the submucosa, th, and confident is characters from the submucosa, th, and confident is characters from the submucosa, th, and confident is characters from the submucosa, the submuco iflammatory condition that affects e the mouth.

y patches or red, swollen tissues;

burning pain or other discomfort.

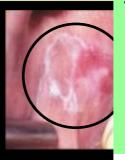

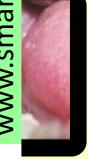

## **Actinic cheilit**

Actinic cheilitis is see patches on the lips.

rough, scaly, discolored

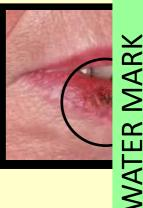

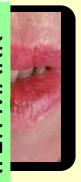

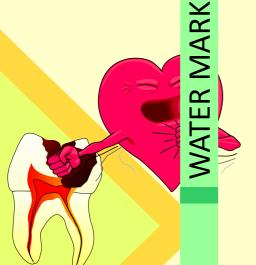

## **Untreated dent** problems...

Can lead to the da of various body or ns!

ne

www.smartdocposters.com

From oral bacteria er transporte This can ca ctions, especially gum disease, s the blood stream and are various body organs.



Heart disea

**Heart** 

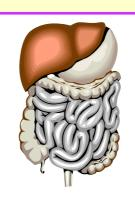

**Stomach problems** 

Inte

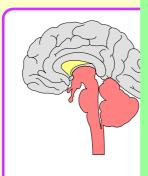

**Damage to** 

**Brain** 

brain

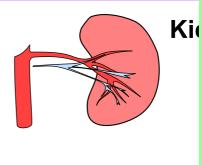

**Kidney problems** 

Dental Seck-up Every 6 Mo Seeps y 1 teeth healthy & str 19!



## **Dental care During** Pregnanc

Frequent dental c months is a must This is to avoid or foetus.

ups at least once in two g the time of pregnancy. ections which may affect the

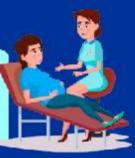



Brush twice daily. Flossing also should be don going to bed.

ly before

d be

**7** 3

Professional teeth ultrasonic cleaning removal of calculus

ing or nust for osits.

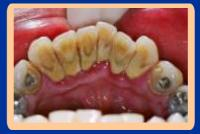

**Cleaning sh** done once months

www.smartdocposters.com nditions seen during Pregn CY

## **Some oral**

**Pregnancy gingi** 

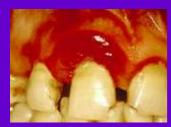

en red gums and ing while brushing occur.

**Pregnancy tumors** 

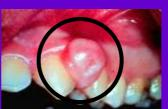

**Painless** the gum not cand They sul child bir

ing of ey are after

### **Premature**

Excessive bacte from oral infections can e to the blood stream and car premature de Ery!

## livery

≥use

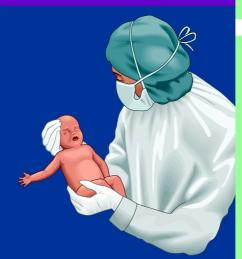

**NATER MARK** 

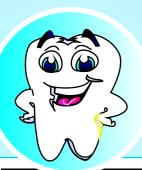

## MATER MARK **Teeth**

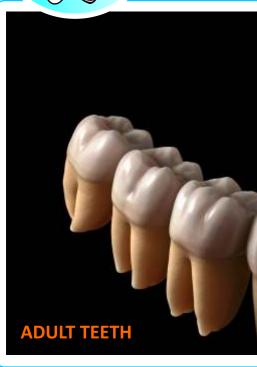

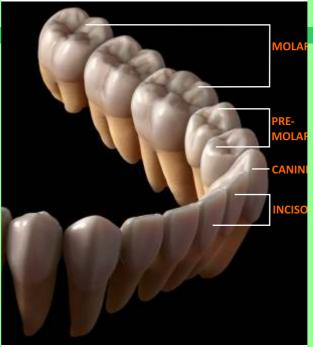

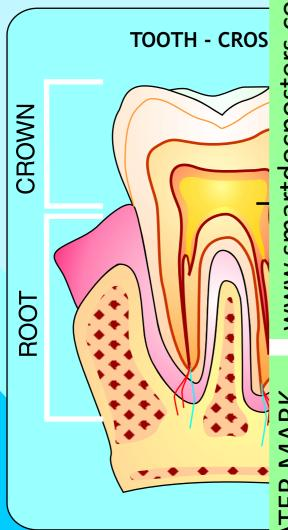

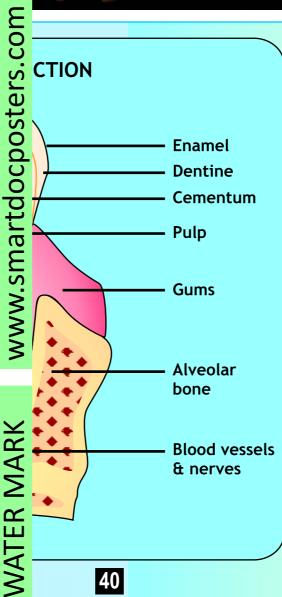

**WATER MARK** 

www.smartdocposters.com

# **WATER MARK**

## The need for taking **WATER MARK**

### What is DENTAL O.P.G?

An Orthopantomo panoramic scannir the upper and low

An OPG provides the Jaws, Teeth, a n (OPG) is a ental X-ray of aw.

verall view of oints.



The DENTAL O.P.G of mi here ,the erupting permanent

www.smartdocposters.com ntition

When a **Den** 

To find out bone los

For removal of impa

For doing multiple r anal treatment.

For placement of de

For diagnosing jaw

## **OPG** Should be taken?

To get an idea abou the eruption pattern & jaw growth.

Before doing orthod \( \bigsec \) c treatment to correct malalignment of tea

cases of severe gum disease.

I teeth.

implants

₩ :ure .

**WATER MARK** 

## GOLDEN RULES FOR GOOD OI EL HEALTH



Brush twice a da H before going to

at night

Change your too every 2 months Do not use fraye

**Professional Too** should be done

Avoid in betwee and sticky food

brush rushes.

Cleaning (Scaling) e in 6 months.

nacks fs.



**KEEPS YOUR TEETH HEALTHY & STRONG** 

## w.smartdocposters.com WHEN TO VISIT YOUR DE IST?

**Paining Tooth** 

Teeth alligr

alters...

**Bleeding Gums** 

**Spaces bet** 

**Teeth** 

**Bad smell in Mouth** 

**Mobility of** 

**Mobility of Teeth** 

Discoloration

Teeth

**Sensitive Teeth** 

Food gets f between Te ently lodged

## Have a life



free of Dental problems

YOUR CLINIC DETAILS WILL BE ADDED HERE

All about

Dental treatment

SMART DDC®
www.smartdocposters.com
E-mail -info@smartdocposters.com

Issued in interest of Public Dental Health

## YOUR CLINIC DETAILS WILL BE ADDED HERE



**Patient Information Manual** 

